

SureSmile® Aligners

Mild Class III - Anterior Crossbite, Spacing

Case Study #04

Courtesy of Dr. Antonino Secchi



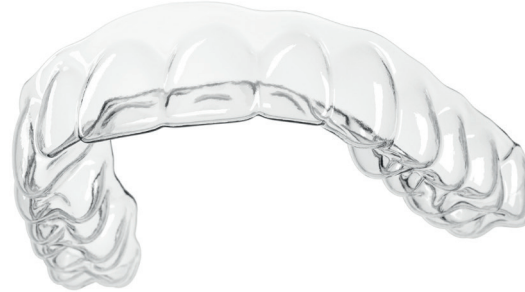

Age: 34 years old **Gender:** Female

Patient Primary Concern

I don't like the gaps in between my teeth

Diagnosis

- Mild Class III
- Moderate spacing upper and lower arch
- Midlines off 1.5 mm
- Crossbite upper right lateral incisor and canine
- Missing lower right 2nd bicuspid

Treatment Duration: 10.5 Months **U:** 41 **L:** 33

Treatment Plan

- Close all spaces, correct right crossbite
- Increase buccal tip to upper right 3 and lingual crown torque to lower right 3
- Coordinate upper and lower arch and maintain occlusal plane
- Correct midlines and leave adequate space for implant restoration of lower right second premolar

Results

- All main objectives were achieved
- Crossbite was corrected, upper and lower midlines are aligned and all spaces were closed

Before



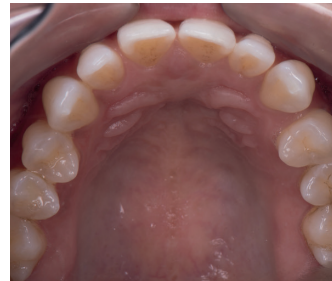

Upper Occlusal

After



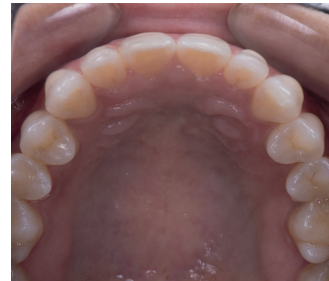

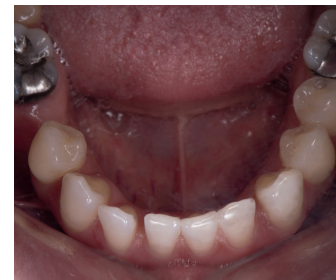

Lower Occlusal



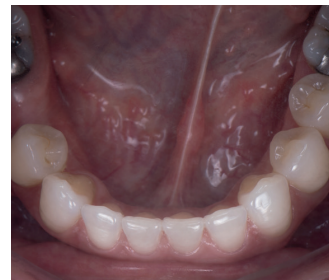

Before



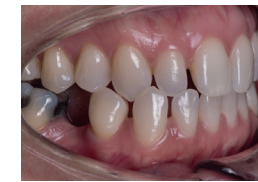

Right Buccal

After



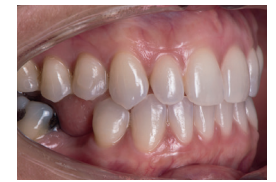

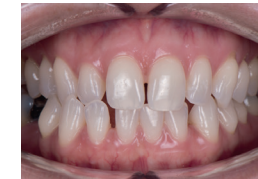

Frontal



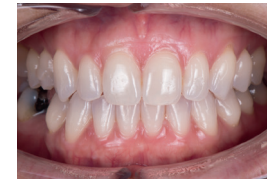

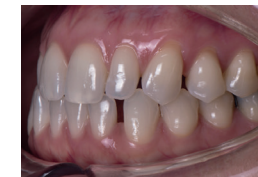

Left Buccal

